Dilemma in Differentiating between Acute Osteomyelitis and Bone Infarction in Children with Sickle Cell Disease: The Role of Ultrasound

Baba P.D. Inusa¹*, Adeola Oyewo¹, Felicity Brokke¹, Gayathriy Santhikumaran², K. Haran Jogeesvaran³

1 Department of Paediatrics, Evelina Children's Hospital, Guy's and St. Thomas' National Health Service (NHS) Foundation Trust, London, United Kingdom, 2 King's College London School of Medicine, London, United Kingdom, 3 Department of Paediatric Radiology, Evelina Children's Hospital, Guy's and St. Thomas' NHS Foundation Trust, London, United Kingdom

Abstract

Background: Distinguishing between acute presentations of osteomyelitis (OM) and vaso-occlusive crisis (VOC) bone infarction in children with sickle cell disease (SCD) remains challenging for clinicians, particularly in culture-negative cases. We examined the combined role of ultrasound scan (USS), C - reactive protein and White blood counts (WCC) in aiding early diagnosis in children with SCD presenting acutely with non-specific symptoms such as bone pain, fever or swelling which are common in acute osteomyelitis or VOC.

Methods: We reviewed the records of all children with SCD who were discharged from our department from October 2003 to December 2010 with a diagnosis of osteomyelitis based on clinical features and the results of radiological and laboratory investigations. A case control group with VOC who were investigated for OM were identified over the same period.

Results: In the osteomyelitis group, USS finding of periosteal elevation and/or fluid collection was reported in 76% cases with the first scan (day 0–6). Overall 84% were diagnosed with USS (initial +repeat). 16% had negative USS. With VOC group, USS showed no evidence of fluid collection in 53/58 admissions (91%), none of the repeated USS showed any fluid collection. Mean C-reactive protein (CRP), and white cell count (WCC) were significantly higher in the OM.

Conclusion: The use of Ultrasound in combination with CRP and WCC is a reliable, cost-effective diagnostic tool for differentiating osteomyelitis from VOC bone infarction in SCD. A repeat ultrasound and/or magnetic resonance imaging (MRI) scan may be is necessary to confirm the diagnosis.

Citation: Inusa BPD, Oyewo A, Brokke F, Santhikumaran G, Jogeesvaran KH (2013) Dilemma in Differentiating between Acute Osteomyelitis and Bone Infarction in Children with Sickle Cell Disease: The Role of Ultrasound. PLoS ONE 8(6): e65001. doi:10.1371/journal.pone.0065001

Editor: Dipshikha Chakravortty, Indian Institute of Science, India

Received March 30, 2012; Accepted April 25, 2013; Published June 6, 2013

Copyright: © 2013 Inusa et al. This is an open-access article distributed under the terms of the Creative Commons Attribution License, which permits unrestricted use, distribution, and reproduction in any medium, provided the original author and source are credited.

Funding: These authors have no support or funding to report.

Competing Interests: The authors have declared that no competing interests exist.

* E-mail: baba.inusa@gstt.nhs.uk

Introduction

Sickle Cell Disease (SCD) is a clinically significant haemoglobinopathy with increasing incidence in developed countries. SCD affects 1 in every 2000 births in England and it is estimated that there are about 12-15,000 SCD patients in the UK [1]. However this pales in significance when compared to Sub-Saharan Africa where over 75% of the world's patients live. The underlying pathology is the obstruction of the microvasculature by sickled red blood cells, resulting in chronic tissue ischaemia and tissue infarction; this may present as pain and/or swelling referred to as vaso-occlusive crisis (VOC). Vaso-occlusive events are the most common acute clinical presentation of SCD in children [2]. A combination of tissue infarction, immunodeficiency due to splenic dysfunction and excess iron leads to increase risk of osteomyelitis in SCD. Salmonella osteomyelitis is several hundred times more likely to occur in children with SCD than in the general population [2-4].

In the acute stage, VOC and osteomyelitis are almost indistinguishable. Both conditions are associated with a rise in

inflammation such as C-reactive protein (CRP) and white cell count (WCC). Although VOC bone infarction is reported to be up to 50 times more common than osteomyelitis in patients with SCD [5,6]. To forestall the development further complication, it is important to establish the correct diagnosis. The gold standard for diagnosing osteomyelitis is a positive blood culture or joint aspirate, but a negative blood culture does not exclude the diagnosis of osteomyelitis (4–6).

Magnetic Resonance Imaging (MRI) is a useful tool in diagnosing osteomyelitis in patients with SCD [6,7]; especially with contrast enhancement [7–9]. MRI scans are not always readily accessible; this may be due either to cost or availability. However ultrasound scans (USS) alone has previously been shown to be a useful investigation in diagnosing osteomyelitis in patients with SCD with sensitivity of 74% and a specificity of 63% [10,11]. The aim of this study was to assess the additional benefit of CRP and WCC as a tool in aiding early diagnosis in children with SCD presenting acutely with bone pain, fever or swelling.

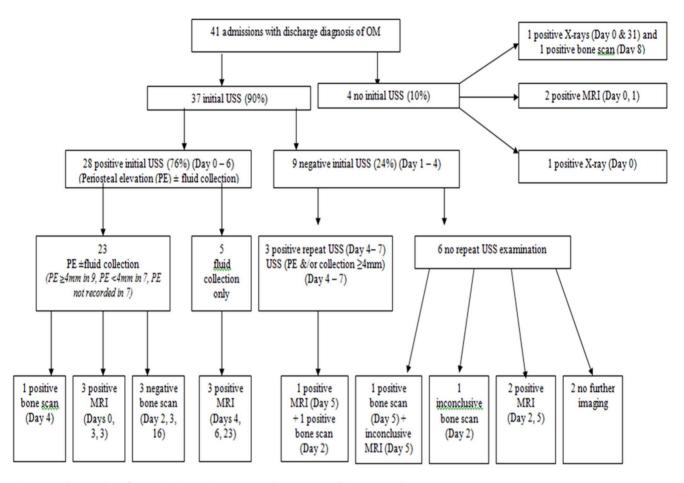

Figure 1. The results of imaging investigations in the osteomyelitis (OM) cohort. doi:10.1371/journal.pone.0065001.g001

Methods

Ethics Statement

This study was reviewed by the Specialty Clinical Audit Directorate at the Trust and approved by the Clinical Governance department. This study was approved by the clinical audit committee as part of clinical governance following a peer review process. Any data for publication must be anonymised. This document has no patient identifiers in whatever form. According to the Governance Arrangements for Research Ethics Committees (GAfREC, 2005) this study does not require IRB review.

Recruitment

The radiology information system (Clinical Research Information System, CRIS) was interrogated to identify all paediatric patients aged 0 to 18 years age who were admitted to our department over a period of 7 years and 2 months (October 2003 to December 2010) with suspected osteomyelitis or VOC and underwent imaging studies as part of the diagnostic work-up see Figure 1 & 2. This information was cross-checked with the SCD database. Chronic OM was excluded. Patient case notes and Electronic Patient Records (EPR) were examined to collect data including symptoms at presentation and results of laboratory investigations including WCC), CRP (Figure 3), blood culture results and bone or joint aspirate results. Findings from surgical interventions where applicable, were also recorded.

Osteomyelitis (OM) Cohort

A total of forty one (41) SCD patients were included in the review with a discharge diagnosis of osteomyelitis.. The discharge diagnosis of osteomyelitis was based on positive radiological findings interpreted together with haematological investigations, blood cultures, and bone or joint aspirate. A positive USS finding for diagnosis of osteomyelitis was defined as presence of a significant periosteal elevation (>0.4 cm) in accordance with (10,11) as shown in Figures 4. All but four US images were review by HJ. The MRI scan (figure 5) and nuclear medicine bone scan was considered to be positive if it was reported by the consultant radiologist as showing changes consistent with osteomyelitis in line with Jain et al, 2008 (7).

Vaso-occlusive Crisis (VOC) Cohort

We included a total of fifty eight SCD patients (table 1) who presented within the study period with features suggestive of OM but had a discharge diagnosis of VOC based on negative blood cultures, radiological findings. Thirty-four patients in this group with a total of fifty-eight admissions; thirteen patients had two or more admissions.

Statistical Analysis

An independent-samples t-test was conducted to compare variables from the osteomyelitis group and VOC group such as duration of symptoms prior to admission and presence of periosteal elevation or fluid collection on USS. Mean CRP and

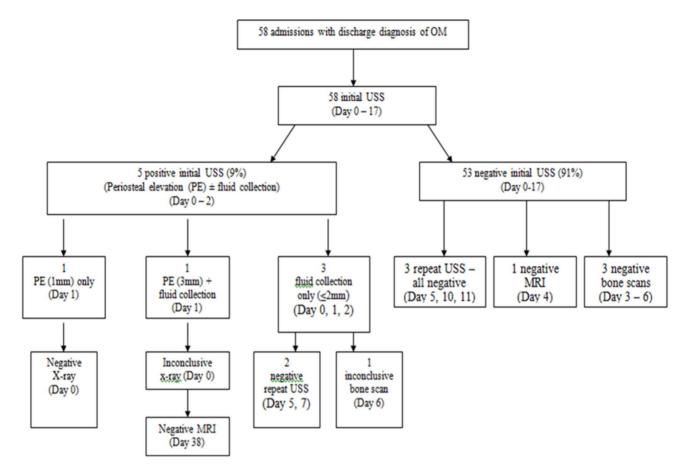

Figure 2. The results of imaging investigations in the vaso-occlusive crisis (VOC) cohort. doi:10.1371/journal.pone.0065001.g002

WCC at presentation as well as maximum CRP from day 0 to day 4 of admission were compared in the osteomyelitis and VOC group using independent-samples t-test. Statistical analyses were performed using Statistical Package for the Social Sciences (SPSS/PASW, version 18.0, Chicago, IL, USA) and differences with a p value<0.05 were considered statistically significant.

Results

Background demographic data including the symptoms at presentation and duration of these symptoms in osteomyelitis and vaso-occlusive crisis cohorts are illustrated in Tables 1, 2, 3 below. Initial and repeat USS findings in both cohorts are shown in Tables 4 and 5. The level of inflammatory marker response shown between the two groups on Table 6.

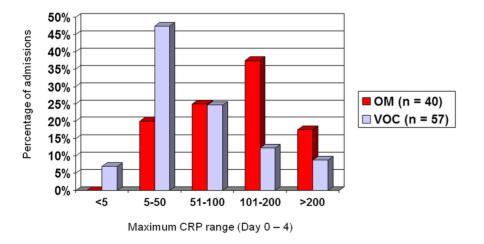

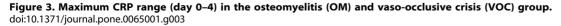

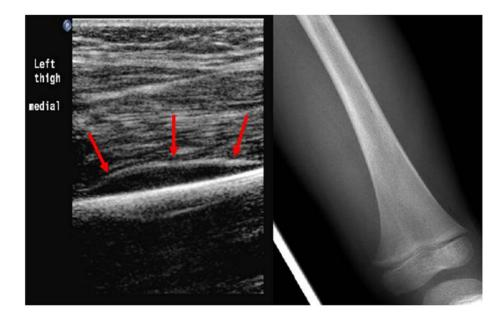

Figure 4. Lower limb USS I a 3-year-old patient with osteomyelitis. doi:10.1371/journal.pone.0065001.g004

Osteomyelitis Cohort

Figure 1 illustrates the results of imaging investigations in the osteomyelitis group, a positive USS was reported in twenty-eight (76%) of the thirty-seven investigations on admissions(≤ 6) and a repeat USS between days 4–7 of presentation, were found to have sub-periosteal fluid collections ≥ 4 mm in depth. Therefore USS was diagnostic in 84%. The remaining six (16%) with negative USS in osteomyelitis group required MRI, to confirm the

diagnosis. Eight of the forty-one admissions in this cohort had a triple phase bone scan on days 2–16 of admission but this was not contributory to final diagnostic category. Mean CRP at presentation 86.4 ± 66.2 and Mean WCC 17.8 ± 6.5 (Table 6). Blood culture was taken in thirty-nine of the forty-one admissions, of these, two (5%) had positive blood culture results. One sample grew *Morganella morganii* – a gram negative bacteria and the other grew *mycoplasma pneumoniae*. A total of eighteen of the forty-one

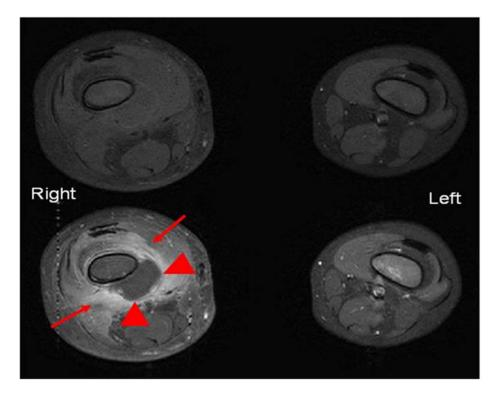

Figure 5. Axial MRI images through the distal femora in a 4-year-old with osteomyelitis. doi:10.1371/journal.pone.0065001.g005

 Table 1. Background data of admissions in osteomyelitis
 (OM) and vaso-occlusive crisis (VOC) groups.

Characteristics	5	OM (<i>n</i> =41)	VOC Group (n=58)
Male (%)		31 (76)	37 (64)
Female (%)		10 (24)	21 (36)
Age, years, M, (S	5D)	5.8 (5)	5.9 <i>(</i> 4 <i>)</i> [†]
Age ranges (%)	<2	8 (20)	5 <i>(9)</i> [†]
	2–4	14 (34)	21 <i>(36)</i> [†]
	5–9	10 (24)	22 <i>(38)</i> [†]
	>9	9 (22)	10 <i>(17</i>) [†]
SCD genotype,	No. <i>(%)</i>		
HbSS		34 (83)	48 <i>(83)</i> [†]
HbSC		7 (17)	8 <i>(14)</i> [†]
HbS/β-thalassen	nia	0	2 (3) †
PMH of OM, No	(%)*	11/36 (31)*	9/50 (18)*

[†]not statistically significant, p>0.05.

*The number and percentage of admissions that were recorded as 'yes'. doi:10.1371/journal.pone.0065001.t001

admissions had surgical incision and drainage at the affected joint, of the sixteen specimens, three grew *Salmonella spp.*

Vaso-occlusive Crisis (VOC) Cohort

Figure 2 illustrates the results of imaging investigations undertaken in VOC cohort. Five of the fifty-eight admissions had initial sub-periosteal fluid collections on ultrasound. Of these, small fluid collections ≤ 2 mm diameter, were noted in three admissions (5%) only. The remaining two (3%) admissions with periosteal fluid 1–3 mm USS. Overall, in this cohort, two cases had MRI scans (4 and 38), both were reported as infarcts. Mean CRP 39.8±52.4 (Table 6) and Mean initial WCC 14.9±6.6). Blood cultures were taken in forty-nine of the fifty-eight admissions, all samples were sterile.

Comparing Initial USS Diagnostic Findings and Haematological Markers of Infection in OM and VOC Groups

The number of days from start of symptoms until presentation was not statistically significant for the osteomyelitis and VOC groups.

There was a significant difference in detection of periosteal elevation [(t (41) = -7.1, p < 0.0005 (two-tailed)] and fluid collection [(t (49) = -3.3, p = 0.002 (two-tailed)] for the osteomyelitis group and VOC groups.

Table 2. Symptoms at Presentation in osteomyelitis (OM) andvaso-occlusive crisis (VOC) groups.

Symptoms	OM Group (<i>n</i> =41)	VOC Group (<i>n</i> =58)
Pain, (%)	40 (98)	58 (100)
Fever >38°C, (%)	16 <i>(39)</i>	25 (43)
Reduced range of movement, (%)	16 <i>(39)</i>	29 (50)
Swelling (%)	33 (81)	38 (66)

doi:10.1371/journal.pone.0065001.t002

Table 3. Duration of Symptoms in osteomyelitis (OM) and vaso-occlusive crisis (VOC) groups.

Duration of Symptoms	OM Group (<i>n</i> =41)	VOC Group (<i>n</i> =58)
Minimum duration (days)	1	1
Maximum duration (days)	30	20
Mean duration (SD) (days)	5.6 (5.5)	4.7 (3.4)

doi:10.1371/journal.pone.0065001.t003

There was a significant difference in mean WCC at presentation for the osteomyelitis group (M=17.8, SD=6.5) and VOC group (M=14.9, SD=6.4; t (86)=2.0, p=0.046, two-tailed). There was also a significant difference in mean CRP at presentation for the osteomyelitis group (M=86.4, SD=66.2) and VOC group (M=39.8, SD=52.4; t (63)=3.5, p=0.001, two-tailed). Mean maximum CRP for OM=119.2, SD=73.6 and VOC=70.5, SD=71.2; t (91)=3.2, p=0.002, two-tailed).

Our findings indicate that significant elevation in CRP and WCC in the presence of bone swelling and fever should trigger USS as a first line test. This also validates the fact that periosteal elevation and/or collection of fluid on USS in children with SCD is highly suggestive of osteomyelitis even in the absence of positive blood cultures.

Discussion

Despite recent advances in diagnostic investigations, distinguishing acute presentation of OM from VOC in culture-negative patients remains a clinical conundrum. Various imaging modalities have been employed in aiding the diagnosis of osteomyelitis each with its benefits and disadvantages [12–14].

USS has been reported to have high sensitivity in diagnosing osteomyelitis in children with SCD [10,11]. Our findings of 76% initial USS sensitivity are consistent with those previously reported [10]. We had an initial false negative rate of 24% which were later confirmed with a repeat USS,/MRI in the presence of high WCC and/or CRP. Williams et al. (2000) [10] reported that USS finding of \geq 4 mm of sub-periosteal fluid collection is a strong indicator of osteomyelitis in admissions with SCD. 32% of admissions in our osteomyelitis group had periosteal elevation or fluid collection \geq 4 mm. Five of the fifty-eight admissions in the VOC group had periosteal elevation even though <4 mm on

 Table 4. Initial USS findings in osteomyelitis (OM) and vasoocclusive crisis (VOC) groups.

Initial USS Findings	OM Group (n = 37)*	VOC Group (n = 58)
Positive USS (%)	28 (76)	5 (9)
Periosteal elevation (PE) only (%)	12 (32)	1 (2)
Fluid collection only (%)	5 (14)	3 (6)
PE+Fluid collection (%)	11 (30)	1 (2)
Negative USS (%)	9 (24)	53 (91)
Mean no. of days after presentation (SD)	1.7 (1.5)	2.2 (2.5)

Note: *USS data for 4/41 admissions in the osteomyelitis group could not be obtained, but reports from other imaging studies (X-ray, nuclear medicine bone scan and MRI) confirmed their diagnosis.

doi:10.1371/journal.pone.0065001.t004

 Table 5.
 Repeat USS findings in osteomyelitis (OM) and vasoocclusive crisis (VOC) groups.

OM (n = 16)	VOC Group (n=4)
13 (81)	0 (0)
5 (31)	0 (0)
2 (13)	0 (0)
6 (38)	0 (0)
3 (18.75)	4(100)
6.9 (5.0)	8.3 (2.8)
	13 (81) 5 (31) 2 (13) 6 (38) 3 (18.75)

doi:10.1371/journal.pone.0065001.t005

initial USS, giving an initial false positive rate of about 9%, repeat USS findings were all negative in this cohort.

Although contrast enhanced MRI have been shown to allow improved definition of the site and extent of bone involvement in osteomyelitis [6,8]; its ability to accurately distinguish between acute presentations of osteomyelitis and infarction in children with SCD is subject to debate. Umans et al (2000) [8] reported that contrast-enhanced MRI could allow accurate distinction between acute infarct and osteomyelitis however this finding was contradicted by Bonnerot et al. (1994) [9] who concluded that enhanced MRI could not reliably distinguish infarction from osteomyelitis. MRI findings were reported as being consistent with osteomyelitis in eleven of the twelve admissions in our osteomyelitis cohort who had MRI scans, one report was inconclusive.

The use of bone scans in differentiating between acute osteomyelitis and VOC has been reported [12–13]. Nuclear medicine scans were not contributory in our series which is consistent with previous reports [6,14]. In our study, eight admissions in the osteomyelitis had bone scans, only two of which were consistent with the final diagnosis.

Limitations

This study has limitations; its retrospective nature meant difficulty was encountered in data collection; six patients were excluded due to insufficient data. Not all admissions with VOC underwent imaging therefore by selecting patients who had imaging as part of their initial work up we may have introduced selection bias towards more severe cases of VOC. One patient in the VOC group was found to have periosteal elevation of 3 mm and fluid collection on initial USS on day 1 of admission, MRI on day 38 revealed a mature infarct in the affected joint in this patient. At the time, a diagnosis of VOC was given and the patient responded to treatment with fluids and analgesia according to the VOC protocol. Although WCC was within normal limits and CRP was only slightly raised at 7.0, in this patient, it is possible

References

- Streetly A, Latinovic R, Hall K, Henthorn J (2009) Implementation of universal newborn bloodspot screening for sickle cell disease and other clinically significant haemoglobinopathies in England: screening results for 2005–2007. J Clin Pathol 62: 26–30.
- Berger E, Saunders N, Wang L, Friedman JN (2009) Sickle cell disease in children: differentiating osteomyelitis from vaso-occlusive crisis. Arch Pediatr Adolesc Med 163: 251–255.
- Piehl FC, Davis RJ, Prugh SI (1993) Osteomyelitis in sickle cell disease. J Pediatr Orthop 13: 225–227.
- Wong AL, Sakamoto KM, Johnson EE (2001) Differentiating osteomyelitis from bone infarction in sickle cell disease. Pediatr Emerg Care 17: 60–63.
- Keeley K, Buchanan GR (1982) Acute infarction of long bones in children with sickle cell anemia. J Pediatr 101: 170–175.

Table 6. Initial C-reactive protein (CRP), white cell count (WCC) and maximum CRP values in osteomyelitis (OM) and vaso-occlusive crisis (VOC) groups.

	OM group (n=41)	VOC group (n = 58)
Initial CRP≥5 (%)	34 (83)	42 (72.41%)
Initial CRP<5 (%)	4 (10)	10 (17)
Initial CRP Not recorded (%)	3 (7)	6 (10)
Mean Initial CRP (SD)	86.4 (66.2) [†]	39.8 (52.4) [†]
*Mean Maximum CRP (SD)	119.2 (73.6) **	70.5 (71.2) ^{††}
Initial WCC >11 (%)	36 (88)	39 (67)
Initial WCC ≤11 (%)	4 (10)	18 (31)
Not recorded (%)	1 (2)	1 (2)
Mean Initial WCC (SD)	17.8 (6.5) ^{†††}	14.9 (6.6) ^{†††}

[†]p = 0.001, two-tailed,

 †† p = 0.002, two-tailed,

^{†††}p = 0.046, two-tailed.

(p<0.05 = statistically significant).*Mean of maximum CRP recorded day 0–4 of admission.

Osteomyelitis (OM) Group: - total number of admissions of patients with Sickle Cell Disease (SCD) and Osteomyelitis (OM).

Vaso-occlusive crisis (VOC) group: - total number of admissions of patients with SCD and vaso-occlusive crises (VOC).

doi:10.1371/journal.pone.0065001.t006

that this could have been a case of sub acute osteomyelitis superimposed on an infarct.

Conclusion

Based on our finding the use of ultrasound for diagnosis of OM is enhanced when taken in combination with the CRP/WCC level on admission. The choice and duration of antibiotic treatment will be guided by the final diagnosis. We suggest a significant elevation of CRP and WCC even in absence of periosteal fluid elevation on initial USS may warrant a repeat USS study or MRI scan to exclude OM.

Acknowledgments

The authors thank Ms. Christina Constantinou for her help with the statistical analysis of the data and Ms Alexandra Riding for her help with the pilot study.

Author Contributions

Conceived and designed the experiments: BI FB AO KHJ GS. Performed the experiments: KHJ BI. Analyzed the data: BI AO KHJ GS. Contributed reagents/materials/analysis tools: KHJ BI. Wrote the paper: AO FB KHJ GS BI. Obtained ethics approval: BI AO.

- Almeida A, Roberts I (2005) Bone involvement in sickle cell disease. Br J Haematol 129: 482–490.
- Jain R, Sawhney S, Rizvi SG (2008) Acute bone crises in sickle cell disease: the T1 fat-saturated sequence in differentiation of acute bone infarcts from acute osteomyclitis. Clin Radiol 63: 59–70.
- Umans H, Haramati N, Flusser G (2000) The diagnostic role of gadolinium enhanced MRI in distinguishing between acute medullary bone infarct and ostcomyclitis. Magn Reson Imaging 18: 255–262.
- Bonnerot V, Sebag G, de Montalembert M, Wioland M, Glorion C, et al. (1994) Gadolinium-DOTA enhanced MRI of painful osseous crises in children with sickle cell anemia. Pediatr Radiol 24: 92–95.

- William RR, Hussein SS, Jeans WD, Wali YA, Lamki ZA (2000) A prospective study of soft-tissue ultrasonography in sickle cell disease patients with suspected osteomyelitis. Clin Radiol 55: 307–310.
- Sadat-Ali M, Al Umran K, Al Habdan I, Al Mulhim F (1998) Ultrasonography: can it differentiate between vasoocclusive crisis and acute osteomyelitis in sickle cell disease? J Pediatr Orthop 18: 552–554
- Rifai A, Nyman R (1997) Scintigraphy and ultrasonography in differentiating osteomyelitis from bone infarction in sickle cell disease. Acta Radiol 38: 139– 143.
- Skaggs DL, Kim SK, Greene NW, Harris D, Miller JH (2001) Differentiation between bone infarction and acute osteomyelitis in children with sickle-cell disease with use of sequential radionuclide bone-marrow and bone scans. J Bone Joint Surg Am. 83: 1810–1813.
- Malcius D, Jonkus M, Kuprionis G, Maleckas A, Monastyreckiene E, et al. (2009) The accuracy of different imaging techniques in diagnosis of acute hematogenous osteomyelitis. Medicina (Kaunas) 45: 624–631.